SPINE

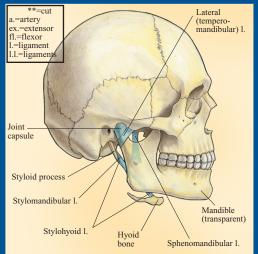

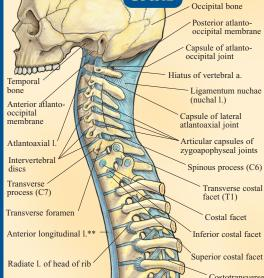

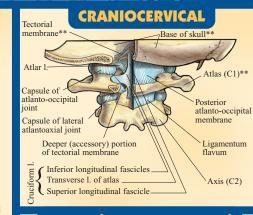

TEMPEROMANDIBULAR JOINT



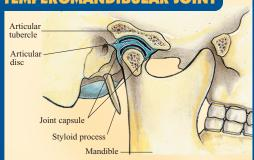

Intervertebral disc*

LUMBAR SPINE

Superior articular

Intertransverse 1

Interspinal

Spinous process

process

Superior costal facet Costotransverse joint Interarticular 1. Intertransverse 1.







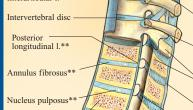

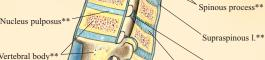

Lateral sacrococcygeal 1.

Coccyx









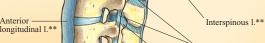

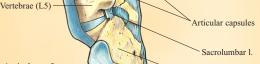

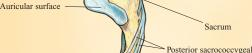

Humerus**

Superior

costotransverse 1.

Joint of head of

Ligamentum

flavum*

Intertransverse 1.

rib (opened)

PELVIS (POSTERIOR VIEW)



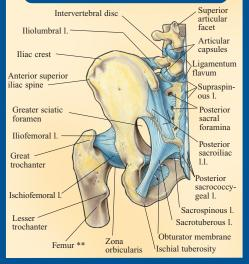

SUPERIOR VIEW)



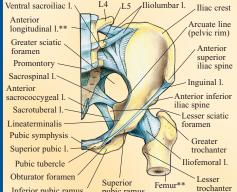

Ligamentum flavun STERNOCLAVICULAR & SHOULDER



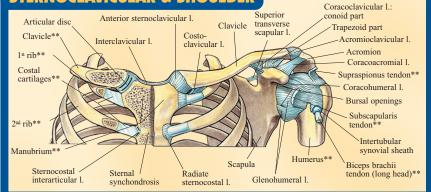

capsule

Transverse

Inferior articular process

ELBOW (LATERAL VIEW)

Annular 1

Biceps brachii Articular Medial capsule epicondyle Radius** Lateral epicondyle

(ANTERIOR VIEW)



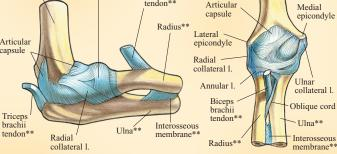

WRIST & HAND (PALMAR VIEW) HIP LIGAMENTS HIP LIGAMENTS (OPENED) Inguinal 1. Sesamoid Symphysis Hip capsule Acetabular pubis Joint capsules Pubofemoral I. Palmar 1.1 Femoral head (palmar plates) Zona cartilage** orbicularis Iliofemoral 1 Acetabular Collateral 1.1 Bigelow) cartilage' Cancellous Capsular 1. Fat pad** bone Palmai metacarnal 1.1 capsule trochanter Pubocap-Palmai carpometacarpal 1.1. sular 1. Hamatometacarpal 1 Hamulus of hamate retinaculum** Radiate carpal 1 Tubercle of Pisohamate 1. Obturator trapezium trochanter Bony membrane Interarticula trabeculi Pisometacarpal 1. Capitate ound 1. Pisiform Transverse Tubercle of Tuberosity acetabular l scaphoid of ischium Ulnar collateral 1. shaft Palmar radiocarpal 1 ntertrochanteric Palmar ulnocarpal 1. trochanter line & capsule Interosseous membrane' Distal radioulnar attachment Ischiocapsular 1 - Radius trochanter cavity joint capsule Ulna **WRIST (DORSAL** KNEE LIGAMENTS (BACK) KNEE LIGAMENTS (FRONT) Dorsal Popliteal surface Dorsal metacarpal 1. Patella Femur carpometacarpal 1.1 Medial condyle of Metacarpal 1 Intercondyler Hamate the femur line Trapezoid Capitate (articular surface) Adductor Lateral condyle of tubercle Lateral condyle Trapezium Adductor of the femu (articular surface) - Triquetrum tubercle Dorsal Anterior Medial Illnar Lateral epicondyle intercarpal 1.1. collateral I epicondyle Medial oicondyle Lateral epicondyle Distal Scaphoid Lateral meniscus radioulnar Anterior menis Medial **Intercondyler** joint capsule cofemoral l Radial collateral I. Fibular (lateral) condyle of Ulna** Posterior collateral 1. the femur Dorsal radiocarpal I.I. Medial meniscus meniscofemoral 1 Medial Radius** Interosseous membrane** Lateral condyle meniscus of the tibia Medial condyle Lateral Medial FINGER (MEDIAL VIEW) of the tibia Head of the condyle of meniscus the tibia Carpometacarpa Intercarpal articulation & 1. articulation & 1.1 Tibial (medial) Radiocarpal Fibular (lateral) Joint Anterior 1.1. of the Tibial (medial) collateral 1. Metacarpal 4 articulation capsule collateral 1. fibular head collateral 1 & 1. Head of the fibula Radius Posterior cruciate Collateral 1.1 Posterior tuberosity Carpal tunnel LL of the fibular Deep Pisiform transverse Hamate & Lateral condyle of Fibul: Fl. retinaculum3 Tibia metacarpal 1. the tibia RIGHT FOOT (LATERAL VIEW) **FOOT (INFERIOR VIEW)** RIGHT FOOT (MEDIAL VIEW) RIGHT Anterior tibiofibular l Fl. digitorum Fl. hallucis longus Inferior ex. retinaculum longus tendon* Medial talo Ex. (hallucis) longus Posterior tibiotalar l. Interosseus talocalcaneal l calcaneal 1. Collateral 1.1. tendon* Fl. digitorum brevis tendon* Tibiocalcaneal 1 Fibula* Dorsal Joint capsules Inferior longitudinal fascicles Fibula** \ Tibia* talonavicular l Deep transverse metatarsal l Talus Anterior tibiotalar l Sesamoids Plantar I.I. (plates) Bifurcate l Superior ex Inferior ex. retinaculum Metatarsal 1 retinaculum Metatarsal 5 Dorsal talonavicular l. Medial cuneiform Posterior cuboidnavicular l. Anterior Plantar metatarsal 1.1 Ex. hallucis longus tendon** talofibular l. Tibialis anterior Dorsal cuneonavicular calcaneal 1. Plantar Posterior Plantar Dorsal cuneonavicular 1.1 talofibular l cuneonavicular l Dorsal intercuneifom 1. Dorsal intercuneiform (Achilles) Cuboid Medial cuneiform Plantar cuboid-Superior peroneal tendon* Peroneus longus navicular 1. Dorsal tarsometatarsal 1.1 retinaculum -Dorsal tarsometatarsal 1.1. tendon Superior Plantar calcaneo Collateral 1.1 Peroneus brevis navicular l Ex. hallucis Calcaneal tendon retinacu-(Achilles) longus tendon* Plantar calcaneocuboid Tibia (medial malleolus) lum tendon* Long plantar l. Tibialis posterior tendon** Navicular Posterior Fibula (lateral malleolus) Calcaneus talocalcaneal l. Dorsal Fl. digitorum Long longus tendon** Calcaneofibular l metatarsal 1.1. Inferior peroneal plantar 1. Articular retinaculum Peroneus Dorsal Fl. hallucis longus longus Plantar capsules Inferior peroneal brevis tendon* cuneocuboid 1.1. tendon* calcaneocuboid l. Superior peroneal Sesamoid Peroneus retinaculum Fl. retinaculum Metatarsal Tibialis anterior Long plantar 1. longus tendon** Dorsal calcaneocuboid l Plantar I.I. (plates) Calcaneus Fl. digitorum brevis** Deep transverse metatarsal NOTE TO STUDENT CREDITS 978-142320732-0 Use this comprehensive study guide in the classroom, in the gym, at home or anywhere you need complete anatomical information. This guide is not designed to take the place of classroom attendance. Images ® Vincent Perez U.S.\$3.95 IZBN-10: 142320732-7 perezstudio.com CAN.\$5.95 Layout: Dominic Thompson All rights reserved. No part of this publication may be reproduced or tra

free downloads & hundreds of titles at quickstudy.com

Customer Hotline # 1.800.230.9522